Uvea:
Iris, Ciliary Body, and Choroid

Denise Goodwin, O.D., F.A.A.O.

1

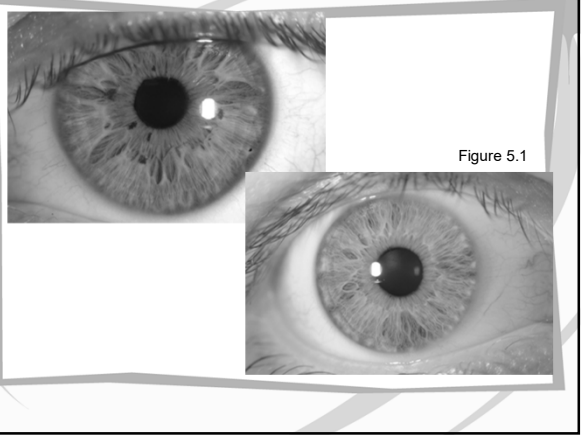


Figure 5.1

2

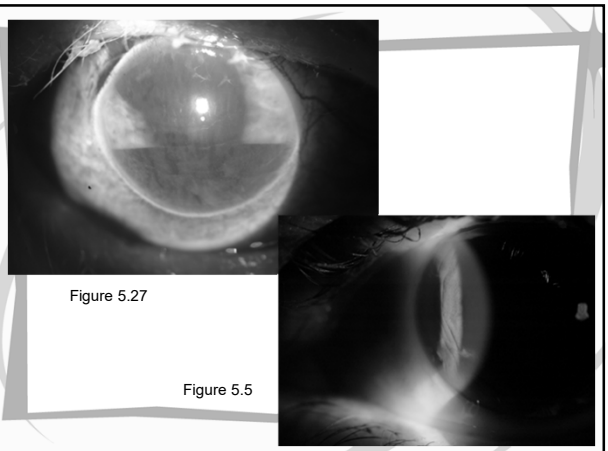
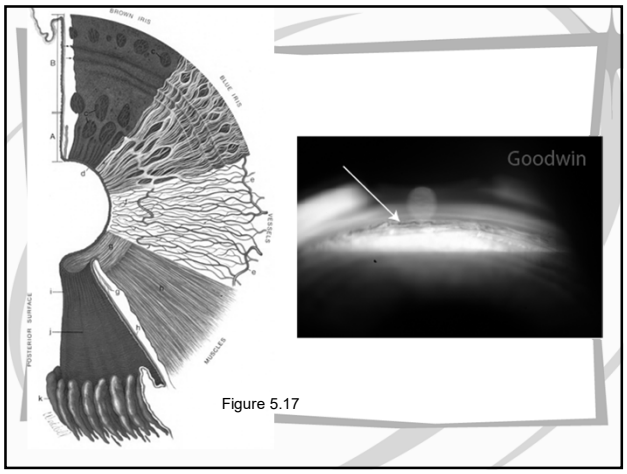


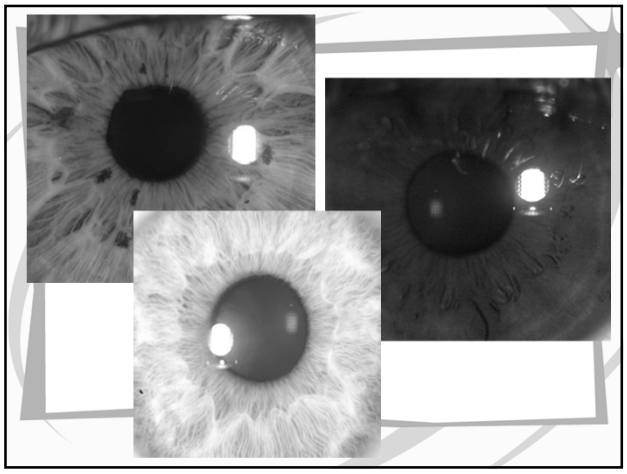
Figure 5.27

Figure 5.5

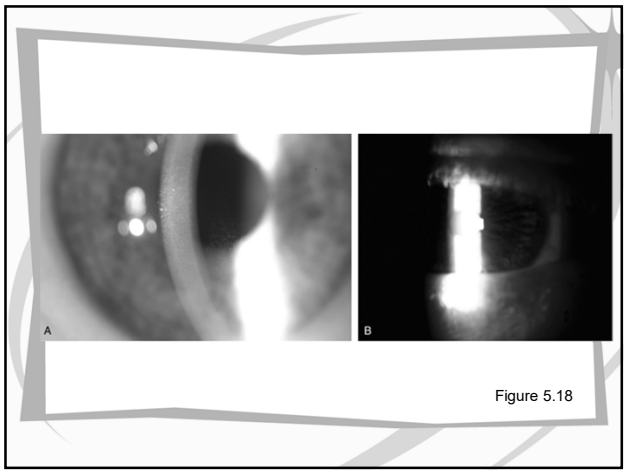
3



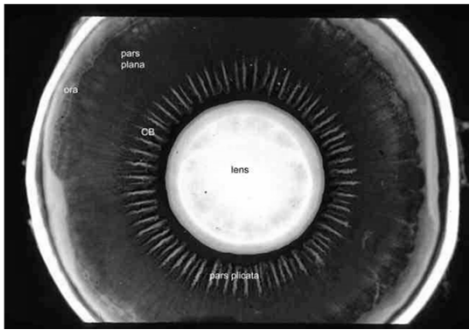
4



5



6



http://www.images.missionforvisionusa.org/

7

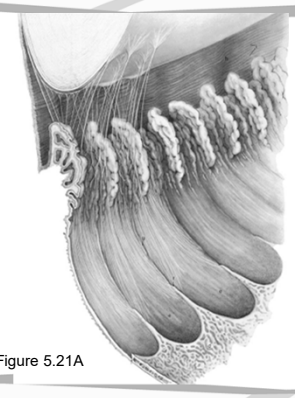


Figure 5.21A

8


Figure 5.22

9

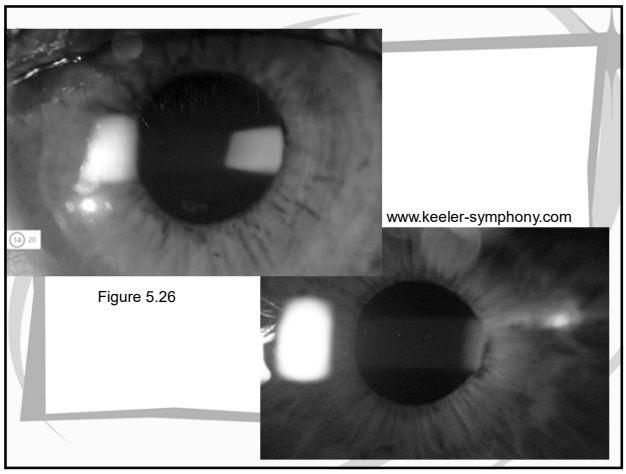


Figure 5.26

10

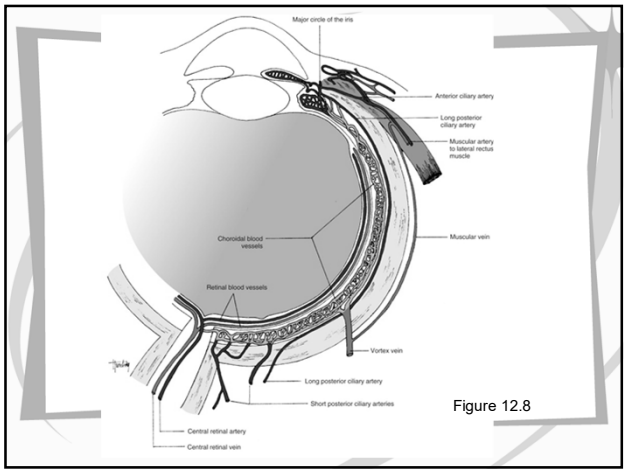


Figure 12.8

11

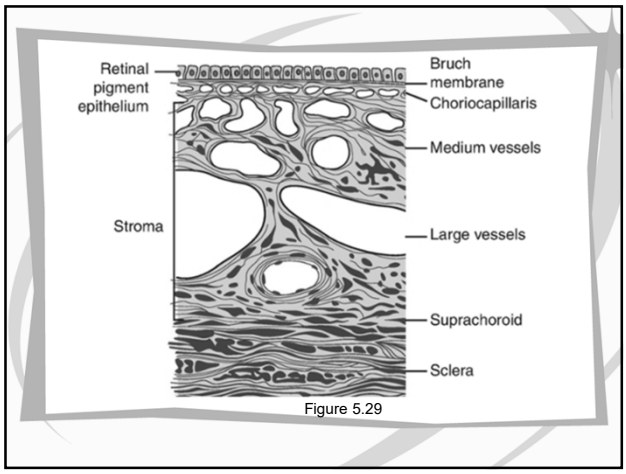


Figure 5.29

12

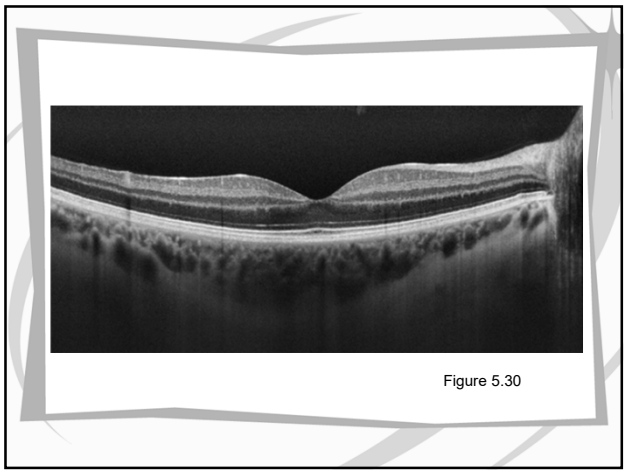


Figure 5.30

13

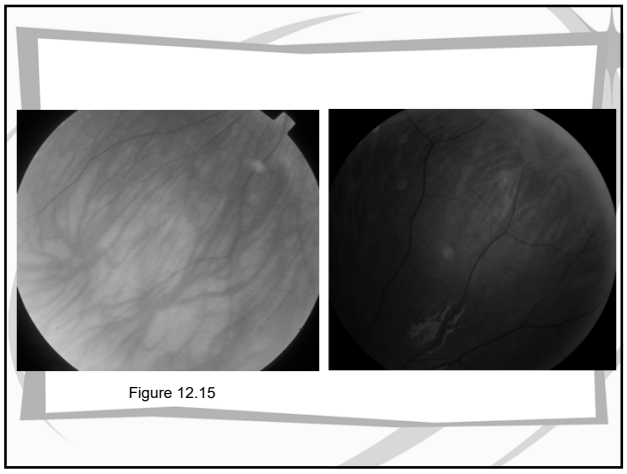


Figure 12.15

14

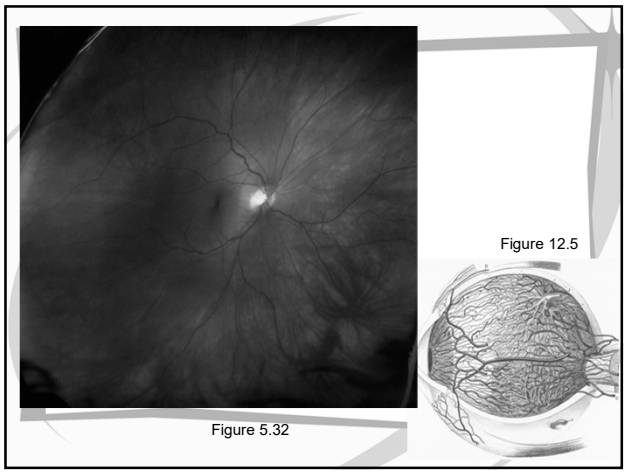


Figure 12.5

Figure 5.32

15



Figure 5.35

16

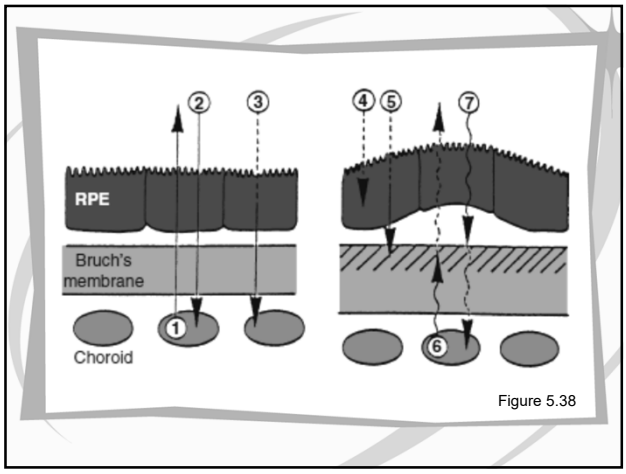


Figure 5.38

17

18